

Supplementary Materials

Surgical and functional outcomes of penoscrotal vaginoplasty in AMAB transgender patients: a comprehensive analysis of patient satisfaction and postoperative findings

Mirko Preto¹, Marco Falcone^{1,2}, Ilaria Ferro¹, Lorenzo Cirigliano¹, Liliana Guadagni¹, Natalia Plamadeala¹, Martina Scavone¹, Emanuele Zupo¹, Massimiliano Timpano¹, Paolo Gontero¹

¹AOU Città della Salute e della Scienza di Torino, Department of Urology, Molinette Hospital, Turin 10126, Italy.

²AOU Città della Salute e della Scienza di Torino, Department of Neuro-Urology, CTO Hospital, Turin 10126, Italy.

Correspondence to: Dr. Mirko Preto, AOU Città della Salute e della Scienza di Torino, Department of Urology, Molinette Hospital, Corso Bramante 88, Turin 10126, Italy. E-mail: mirko.preto@unito.it



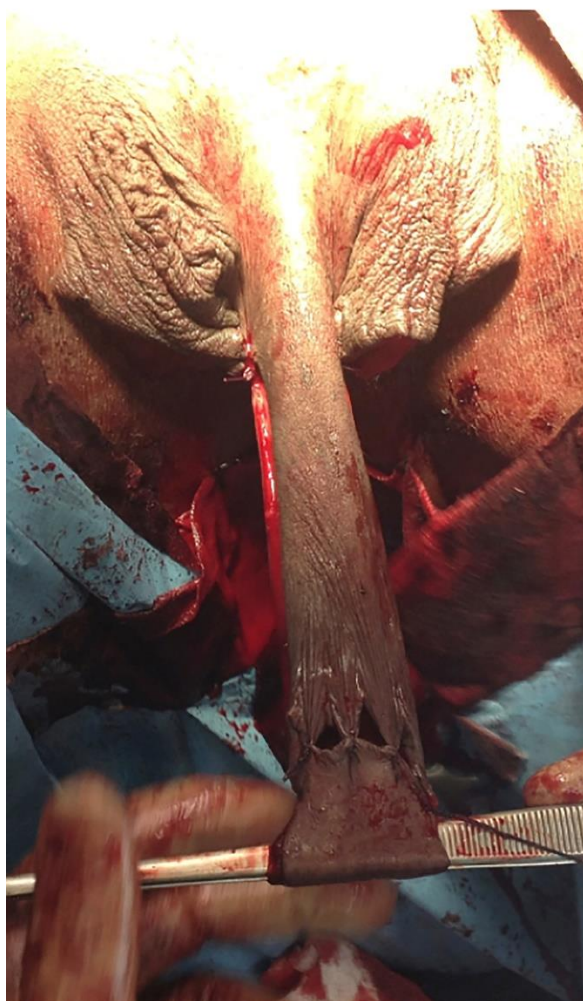

Supplementary Figure 1. Neovaginal lining.



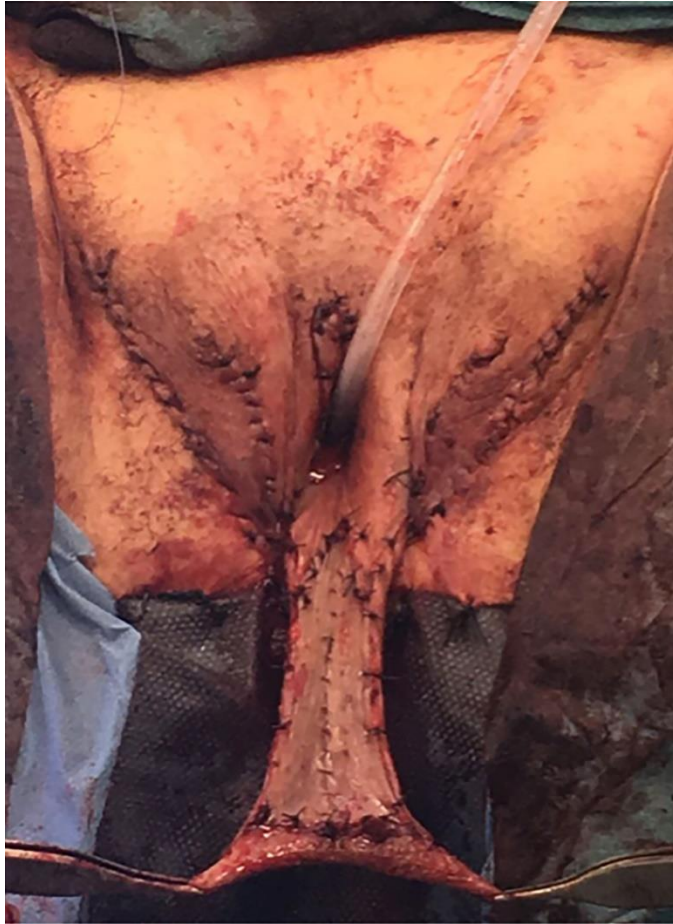

Supplementary Figure 2. Neovaginal lining with FTSG.



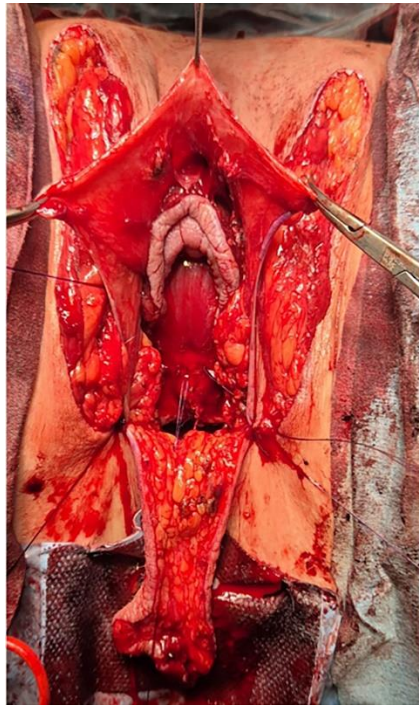

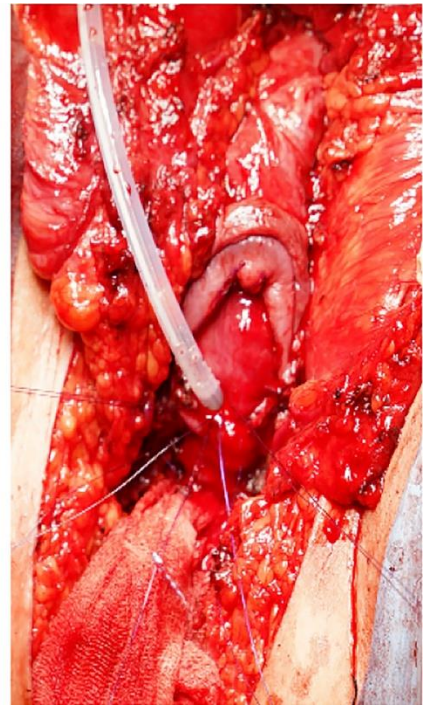

Supplementary Figure 3. Neoclitoral and urethral configuration11.